

IMMEDIATE PFM CROWN FOR 23



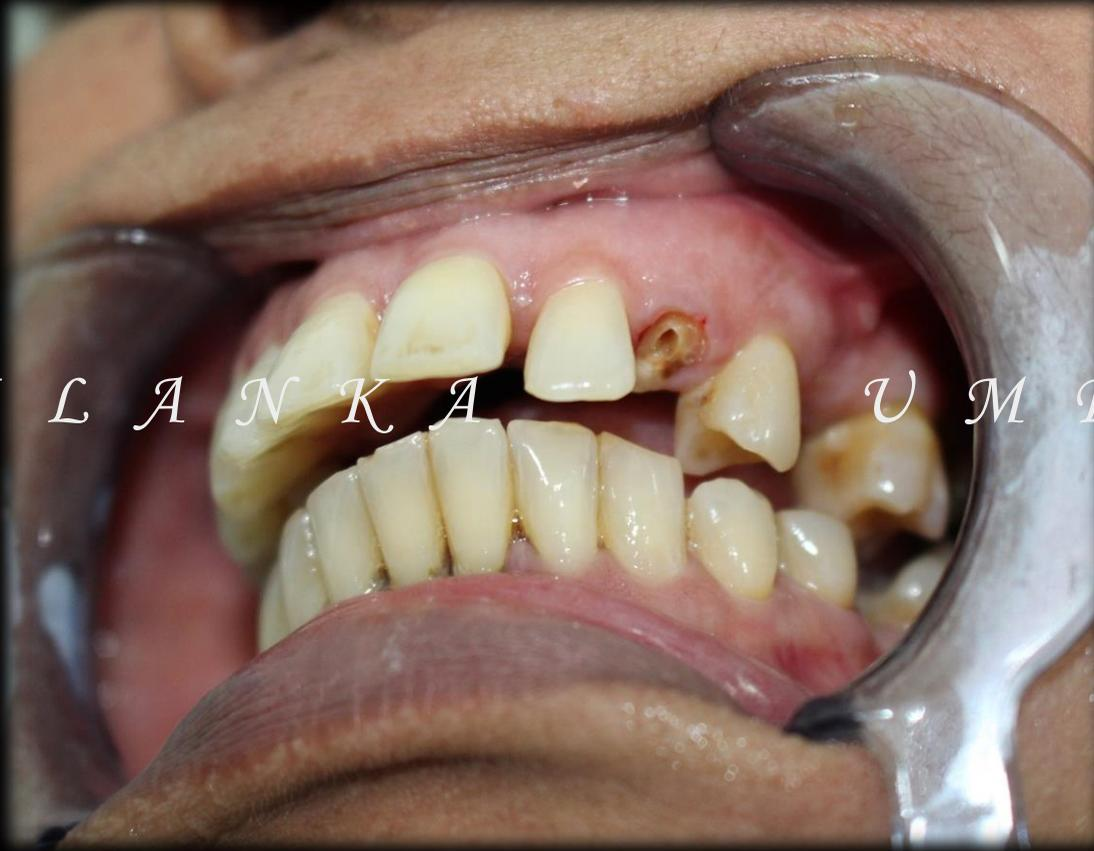

T H I L A N K A U M E S H



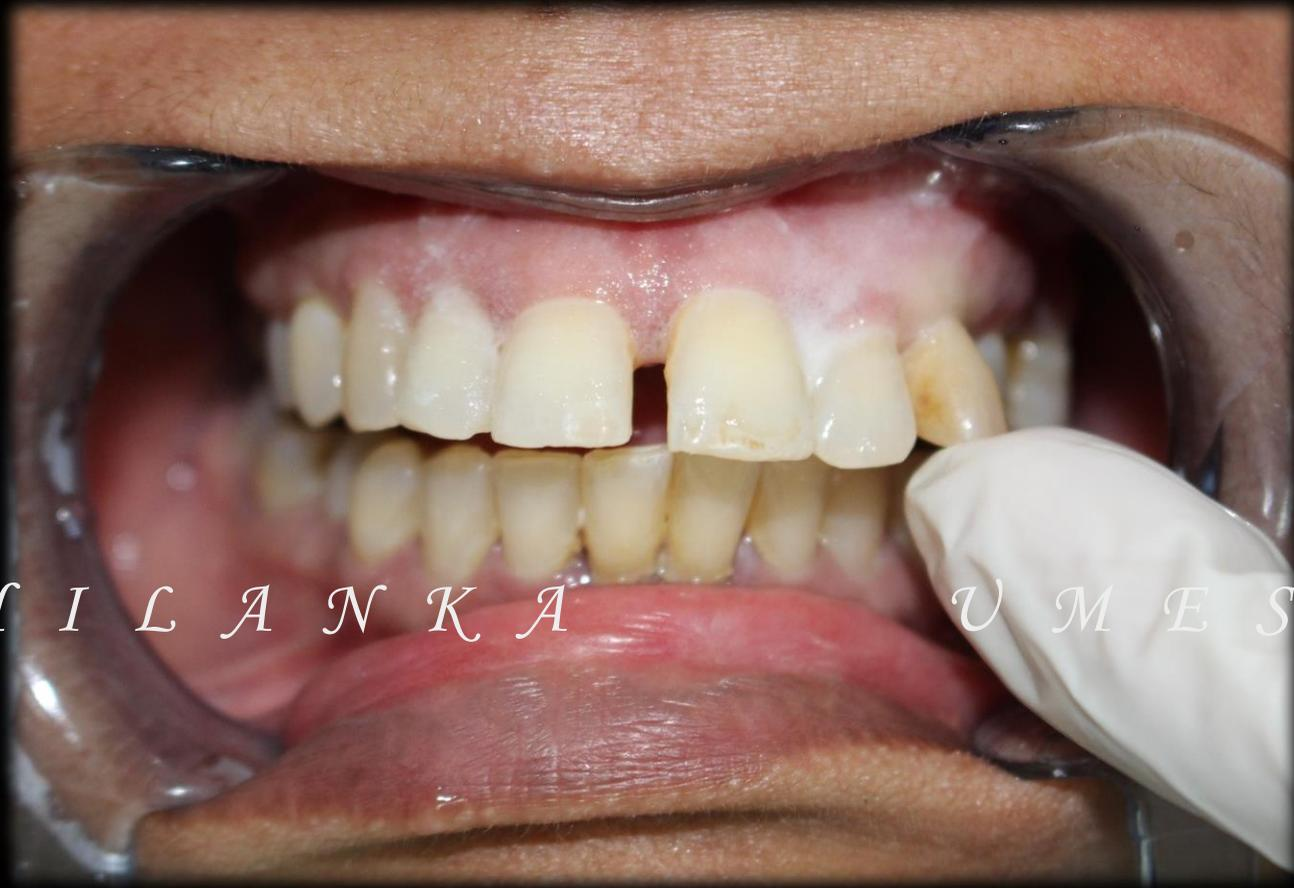

T H I L A N K A

U M E S H

How she came to us in first day.



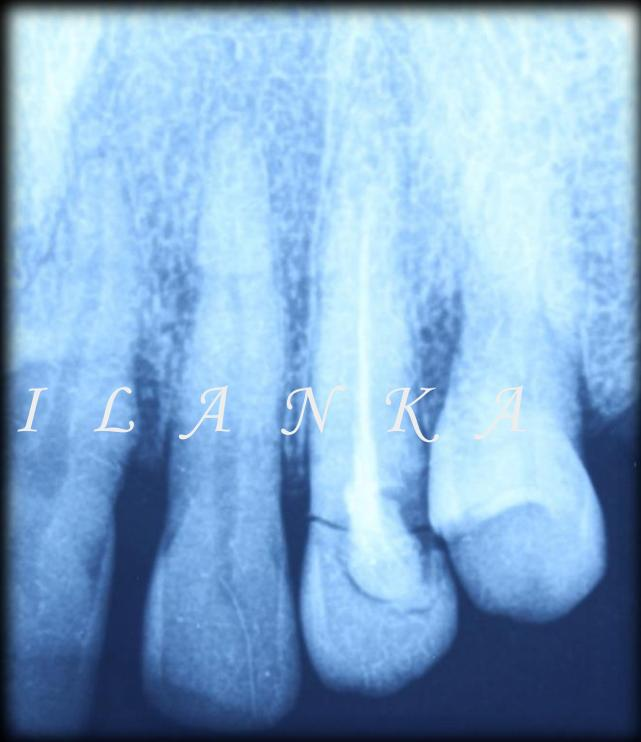

T H I L A N K A



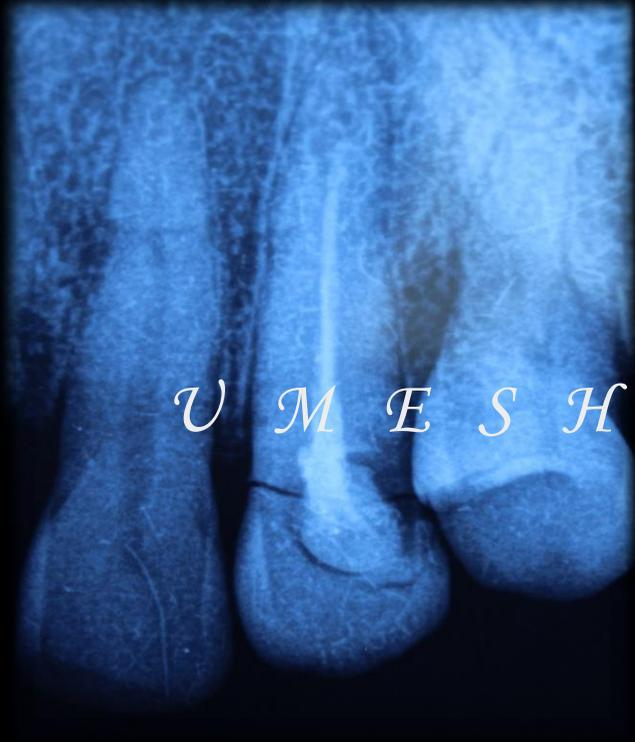

U M E S H

- # This nice lady came to us few days back with fractured 23 with pain. Her 21 & 22 was grade ii mobile,
- # with radiograph we observed that the fracture line on 23 & 22 also root fractured.
- # 23 was root filled 3 years back & it was not complete.
- # she did not had any kind of serious medical conditions.
- # Her main concern is on 23, Because she has done a root filling, she refuse to have any fixed on 21 & 22 (For those she insisted for a denture)
- # she wanted to fixed 23 ASAP.
- # So we planned to do Re-RCT on 23 & post retained crown immediately, Also to fix 21 & 22 with denture after that.
- # We removed fractured tooth piece & prepare it for a immediate crown, first day we sent her with provisional & next day we fixed her crown.

T H I L A N K A

U M E S H



Removed tooth piece





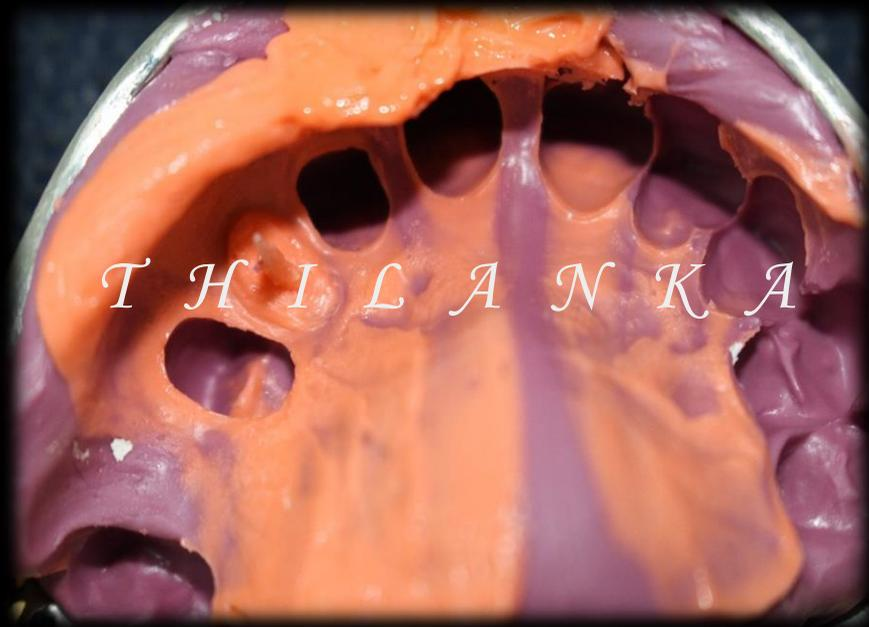

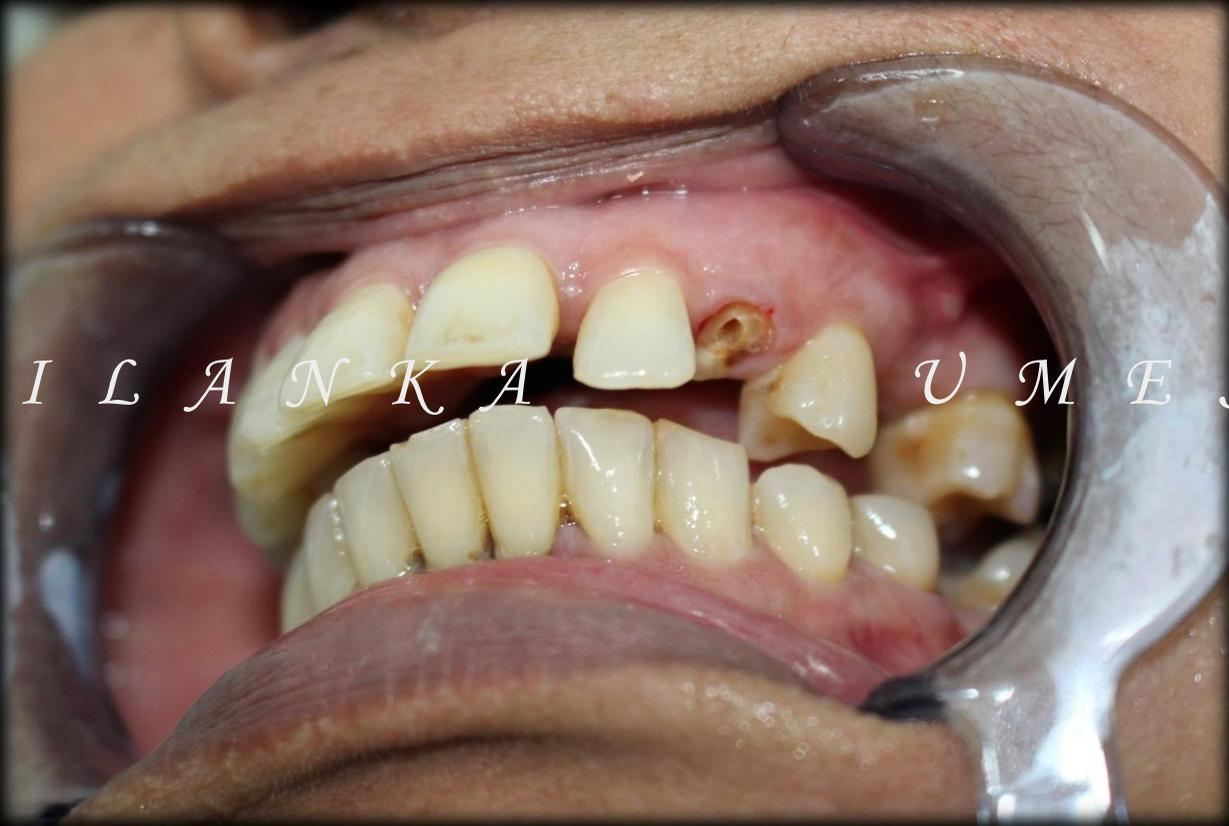

T H I L A N K A U M E S H

After removal of fractured tooth piece.



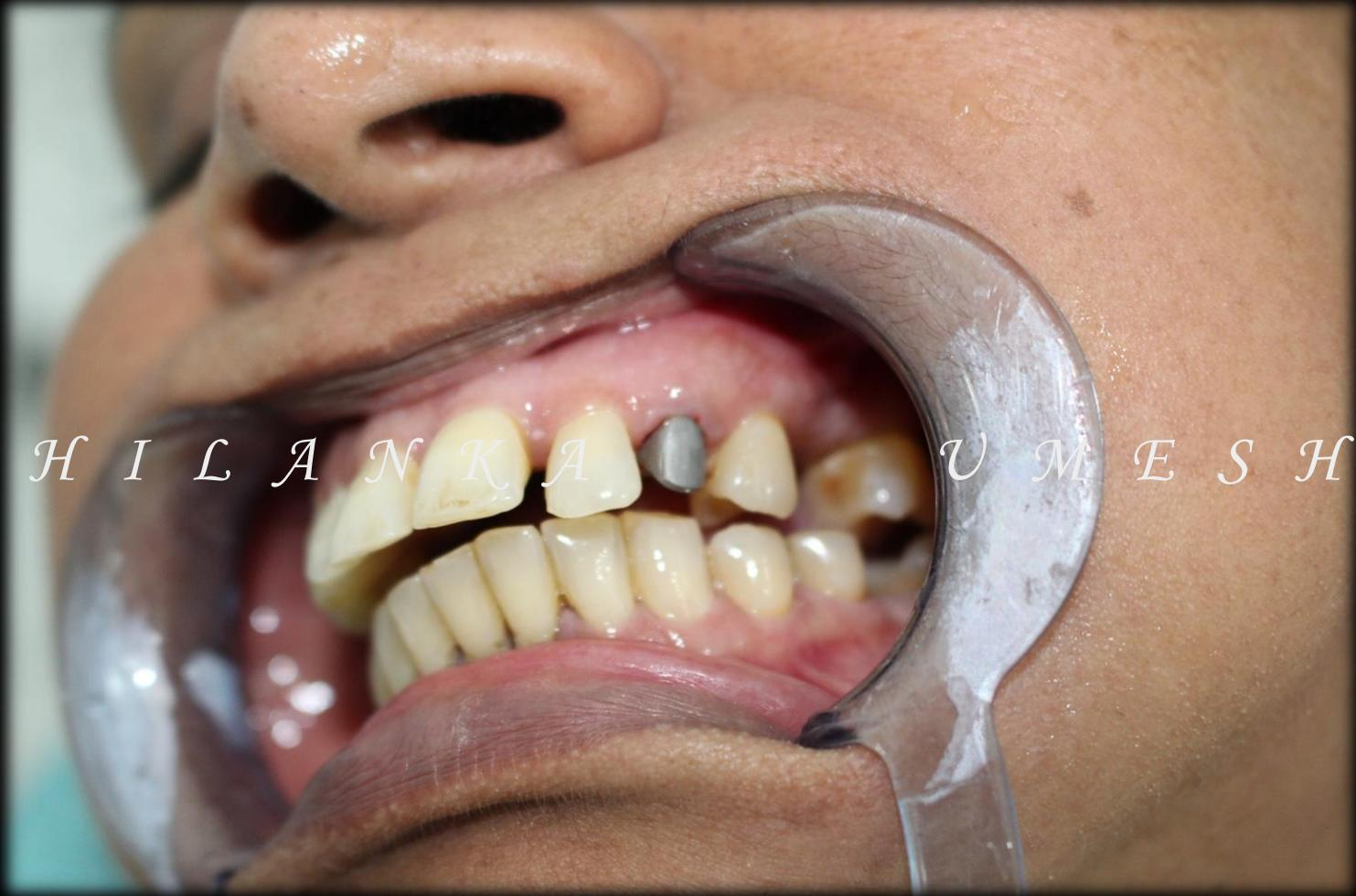

T H I L A N K A U M E S H



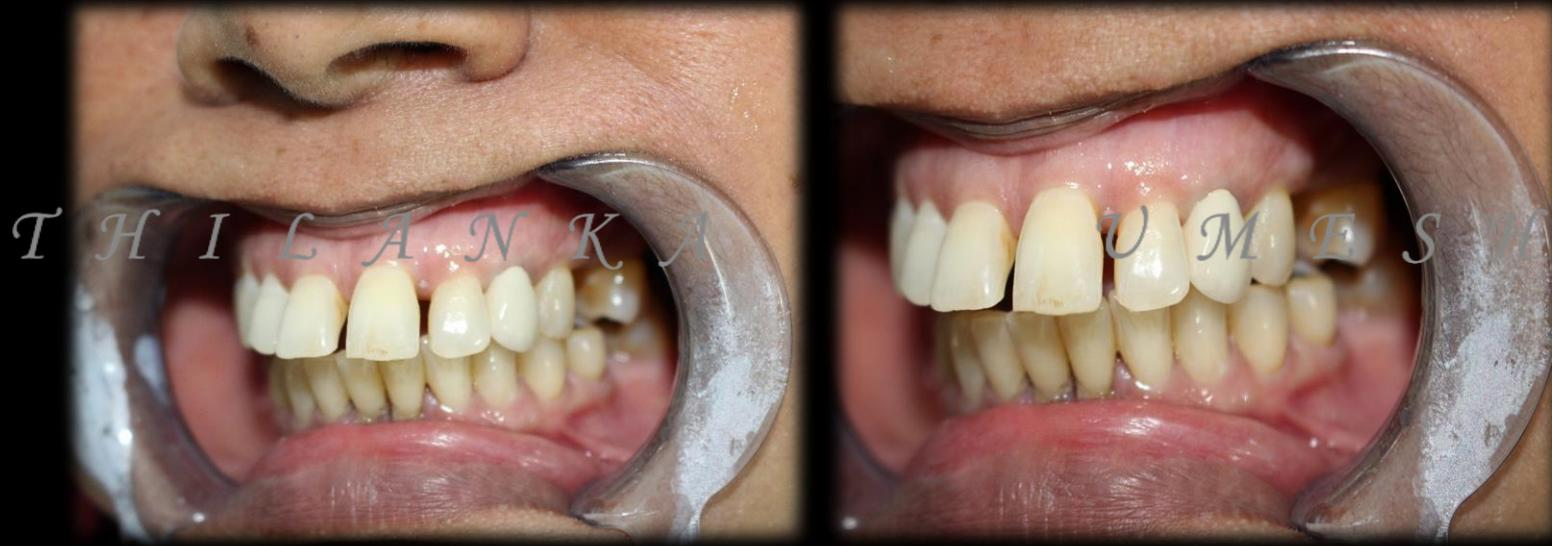

With in 48 hours we fixed 23 with a PFM crown.

As you can see the shade of the crown is little different compared to 21 & 22, she choose the shade & she was really happy with the shade. We are planning to match the shade of the denture with crown.

T H I L A N K A

U M E S H

Thank you!