



Thilanka Umesh



Thilanka Umesh



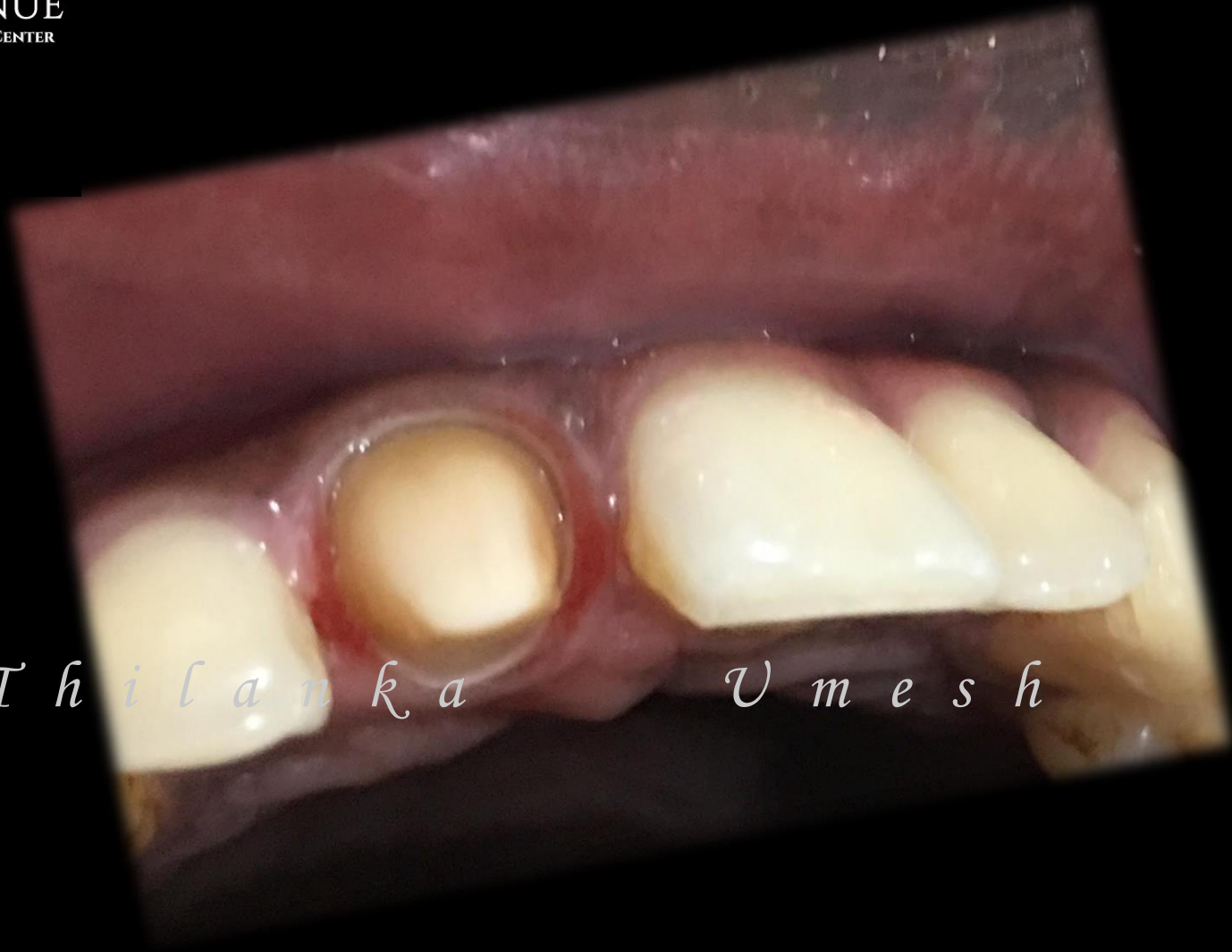

Thilanka Umesh

Crown prep

This patient came to us with discoloured 11 & asked us to managed it immediately

So we done RCT of 11 & prepare it for a lithium disilicate crown.

Gave him a provisional & after 3 days we fixed his crown.

T h i l a n k a U m e s h





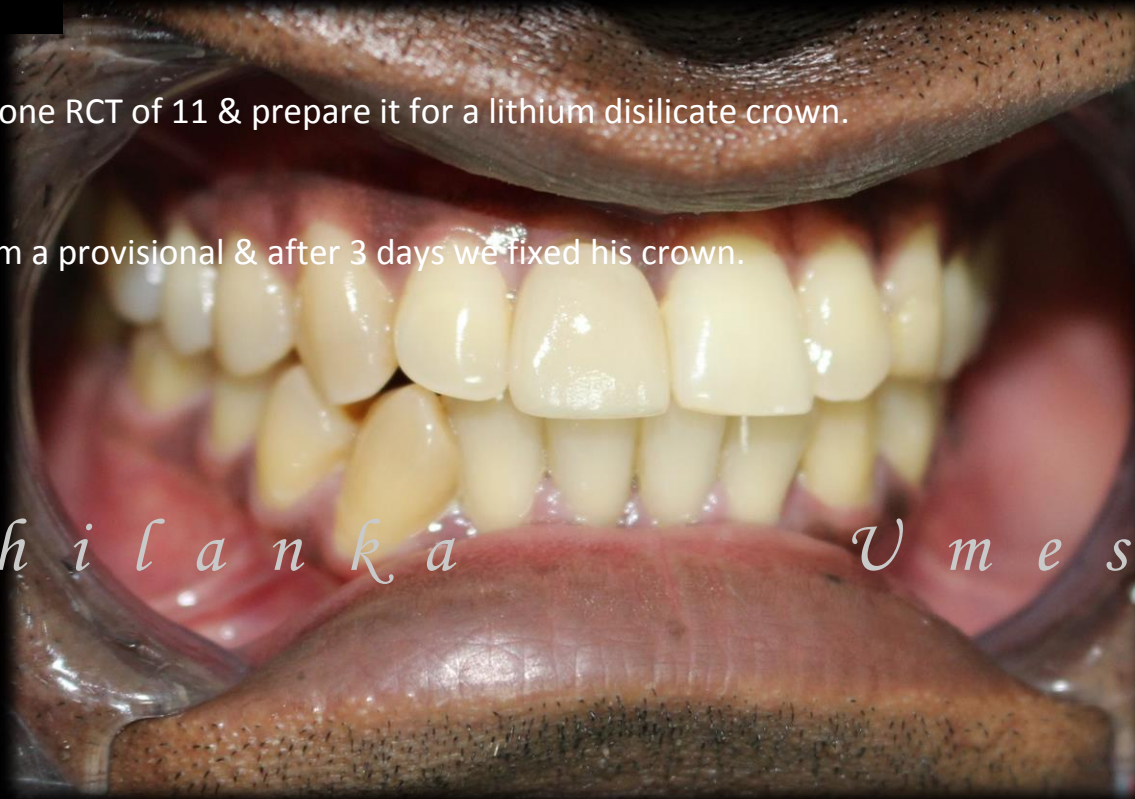

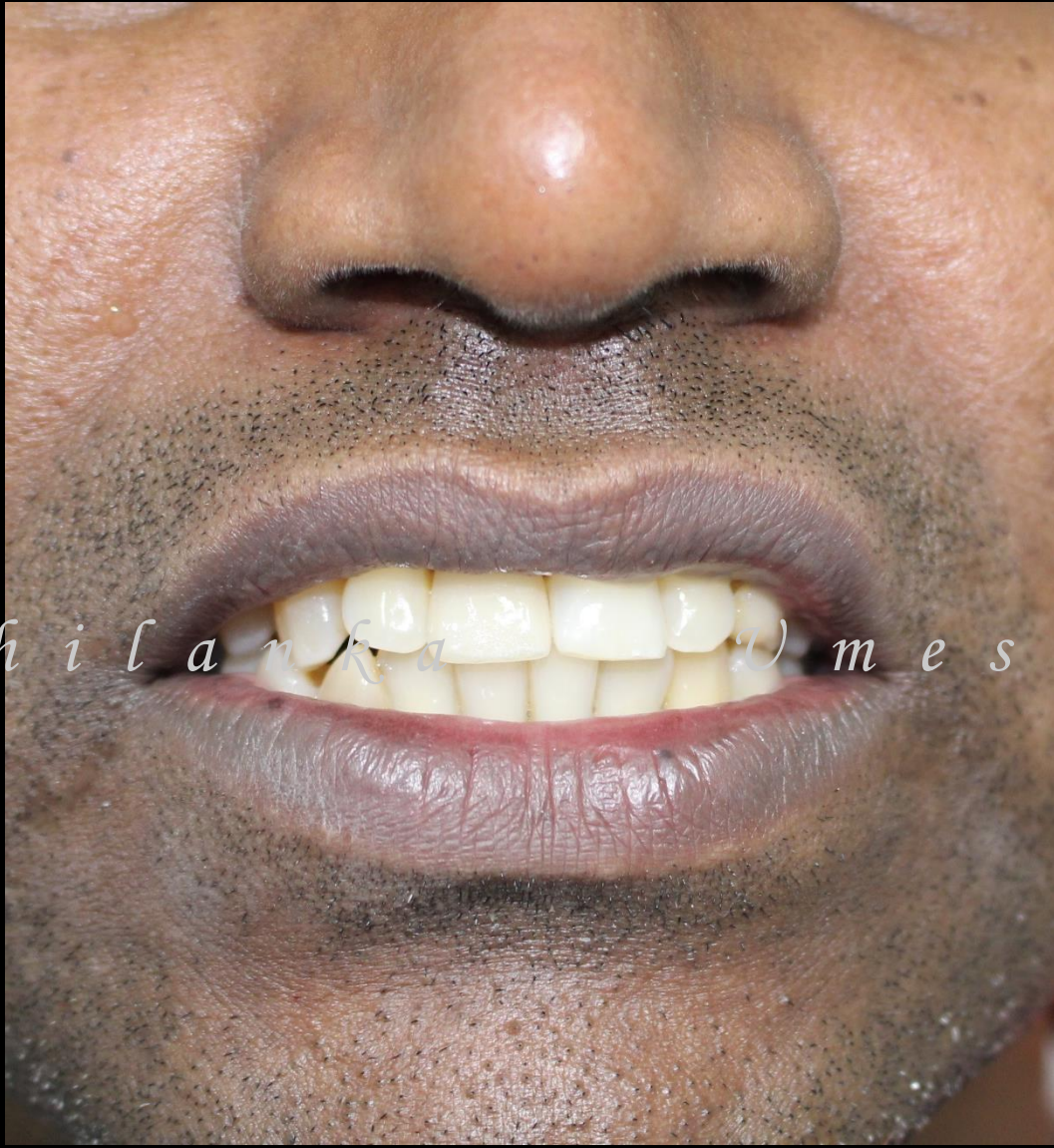

T h i l a n k a U m e s h



How he came to us



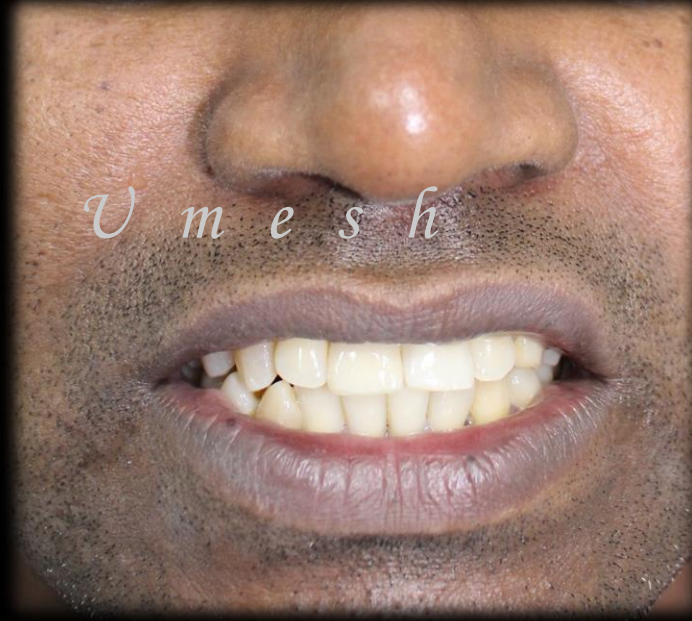

How he leave us with E max crown